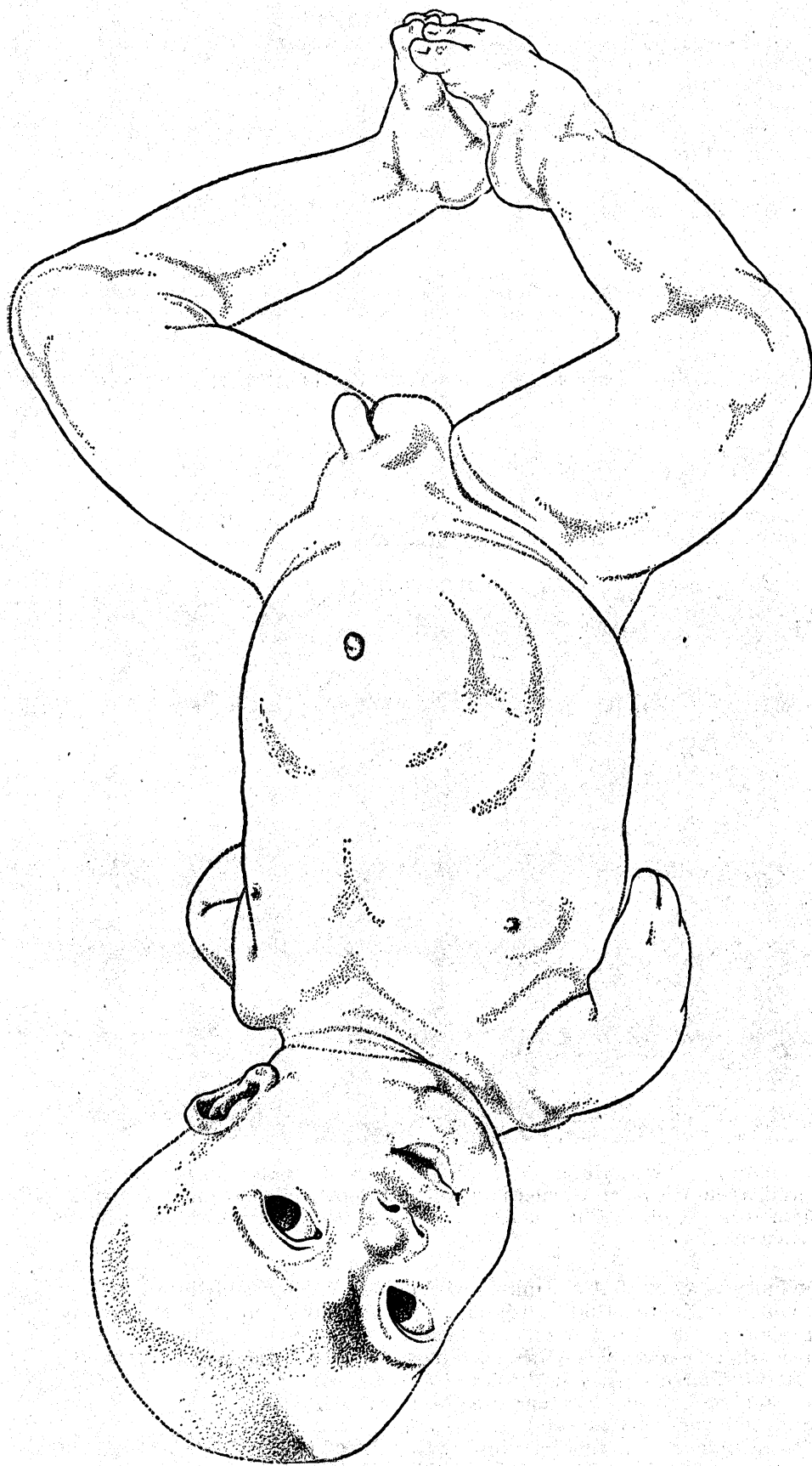




VICTIM OF THALIDOMIDE SYNDROME typically has short, deformed and useless arms and hands. The actual case shown in this drawing displays the hemangioma, or strawberry mark, on the forehead, nose and upper lip, which is the most characteristic (al-

though harmless) feature of syndrome. Other abnormalities that may occur include deformed legs and feet and a wide variety of deformations of the ears, digestive tract, heart and large blood vessels. Most of the afflicted children have normal intelligence.