

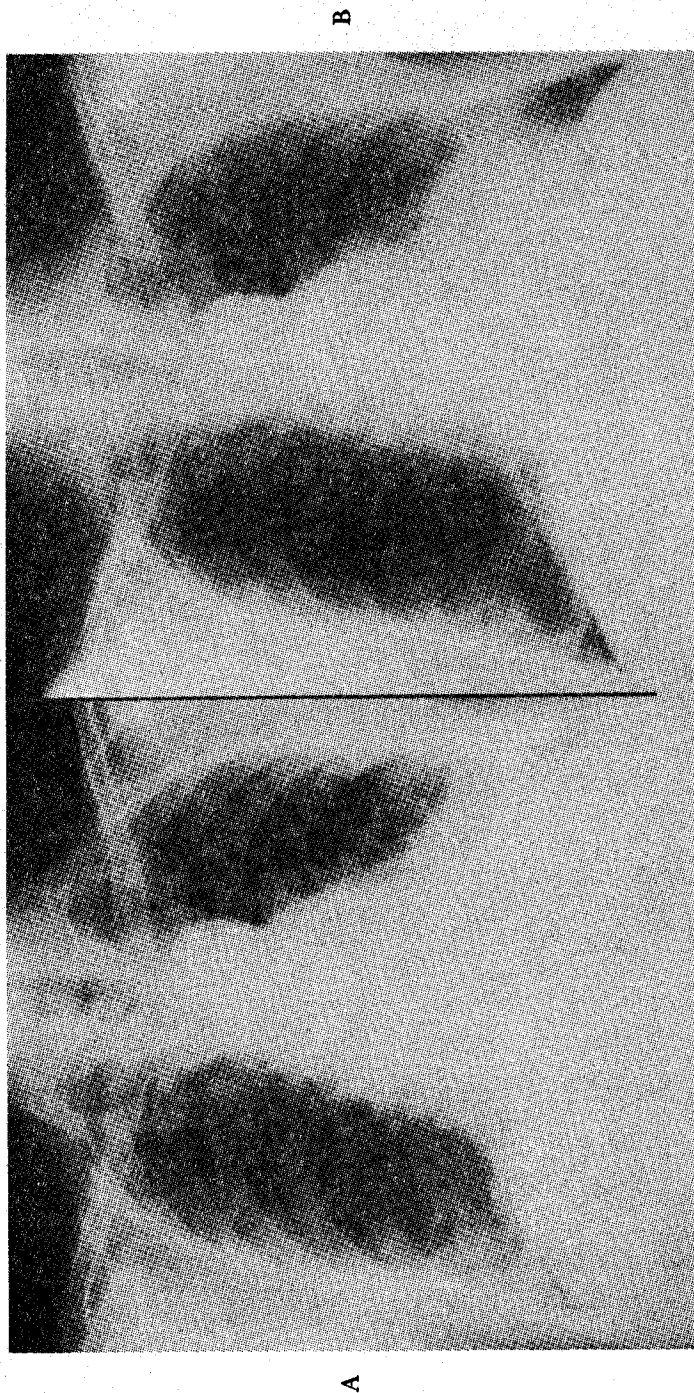


FIGURE 1. Roentgenograms of the chest in Case 4, when Chronic Nitrofurantoin Pneumonitis was suspected, and a diffuse bilateral interstitial process was present (A), and 6 weeks later (B), showing a moderate decrease in the diffuse pulmonary process.