

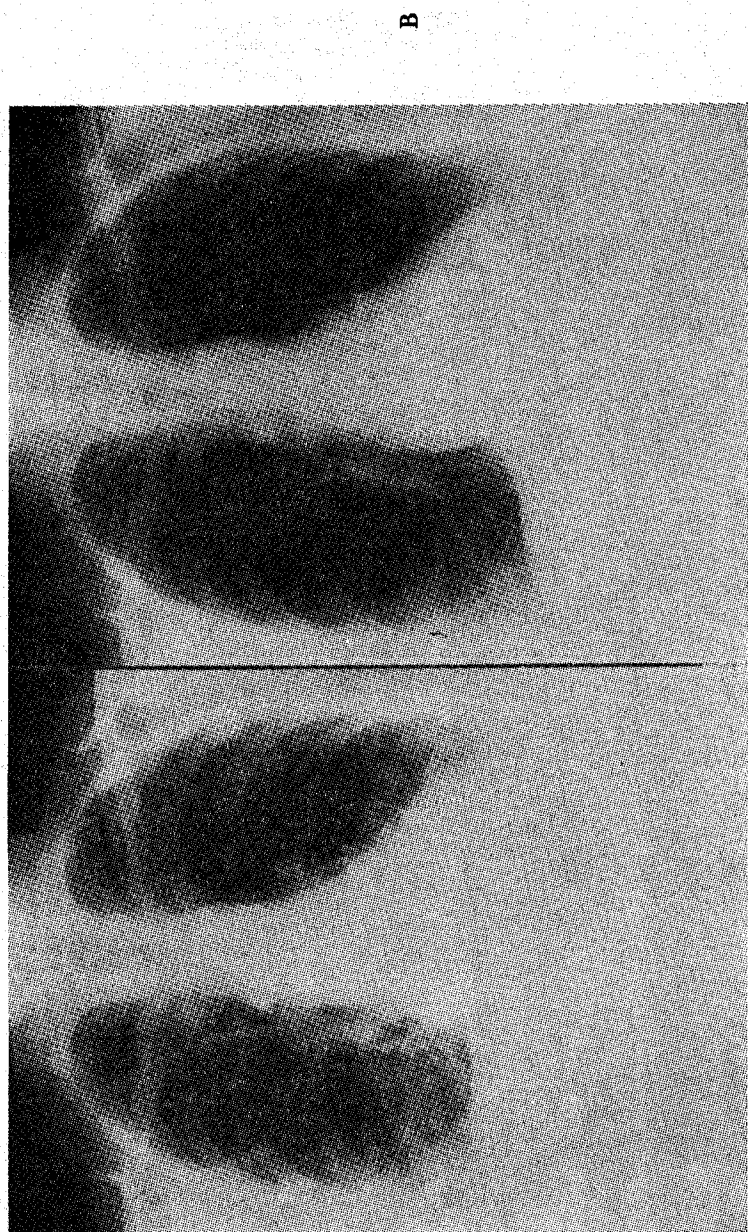


FIGURE 2. Roentgenograms of the chest in Case 5 on admission (A), showing a diffuse bilateral pulmonary process that is most severe at the bases (a Roentgenogram 18 months earlier did not show any abnormality) and 8 months later (B), showing almost complete clearing of the diffuse pulmonary process.