

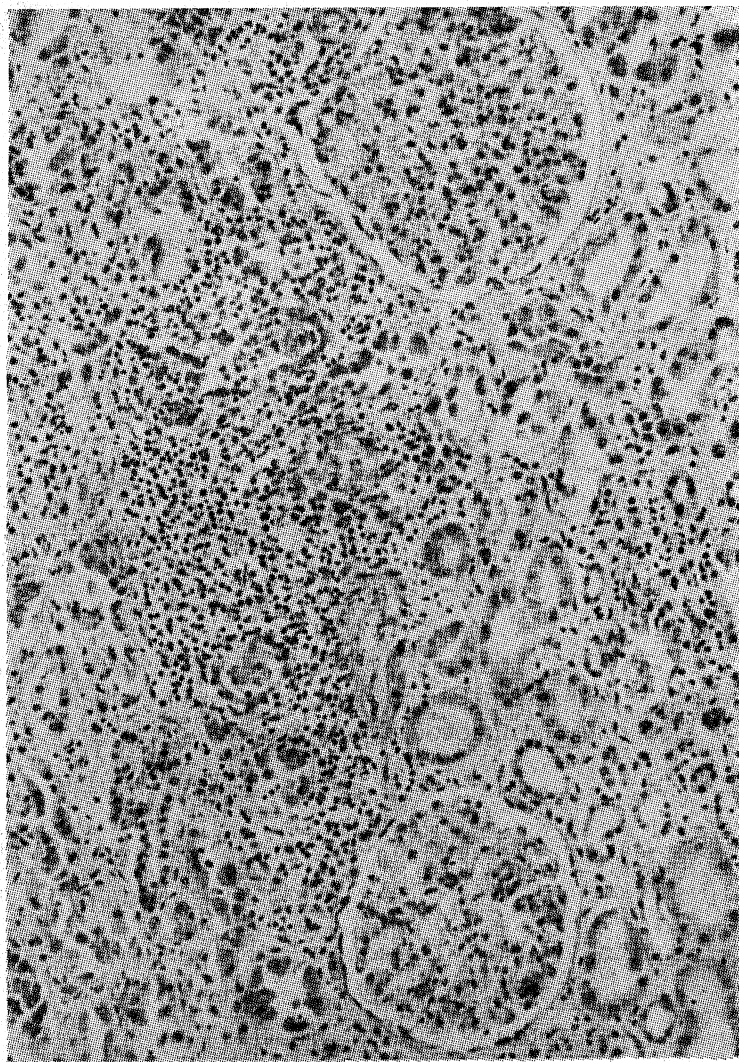


FIGURE 2. Section of Renal Cortical Tissue from M.L. (Hematoxylin and Eosin Stain).

*Irregular interstitial leukocytic infiltration and edema are seen with necrosis of some of the tubules. The glomeruli appear normal.*

lipoid nephrosis, lupus nephritis and sections from normal kidneys obtained at autopsy did not stain with this serum; and addition of the univalent hapten, DPO-amylamine, at a final concentration of  $10^{-2}$ M to the fluorescein-conjugated anti-DPO antiserum completely inhibited the staining. Inhibition was specific since the same concentration of DPO-amylamine did not inhibit fluorescent staining by the antiglobulin serum. The kidney section stained very faintly