

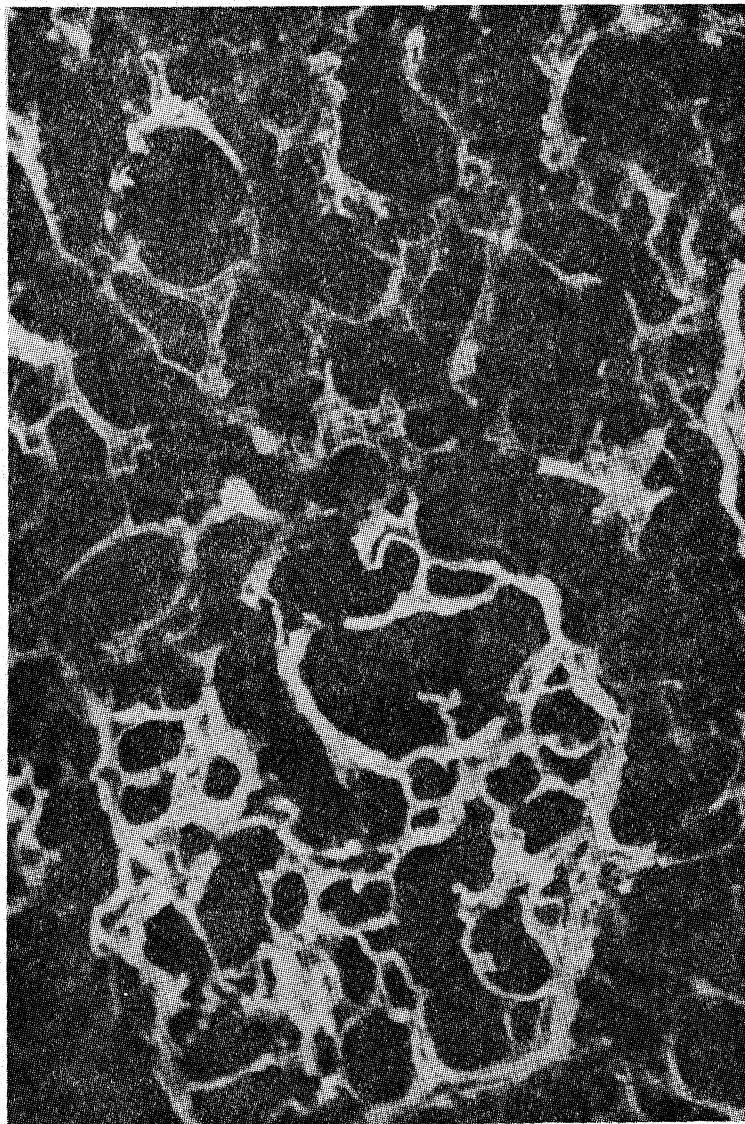


FIGURE 4. *Frozen Section of Renal Biopsy of L.C. Stained with Fluorescein-Conjugated DPO Antiserum.*

Bright, smooth staining is seen outlining glomerular (on the right) and tubular basement membranes.

deposited in the kidney was investigated in the next experiments. If the DPO hapten were part of deposited complexes, extensive washing of the sections with univalent penicilloyl hapten would be expected to dissolve these complexes, thus