

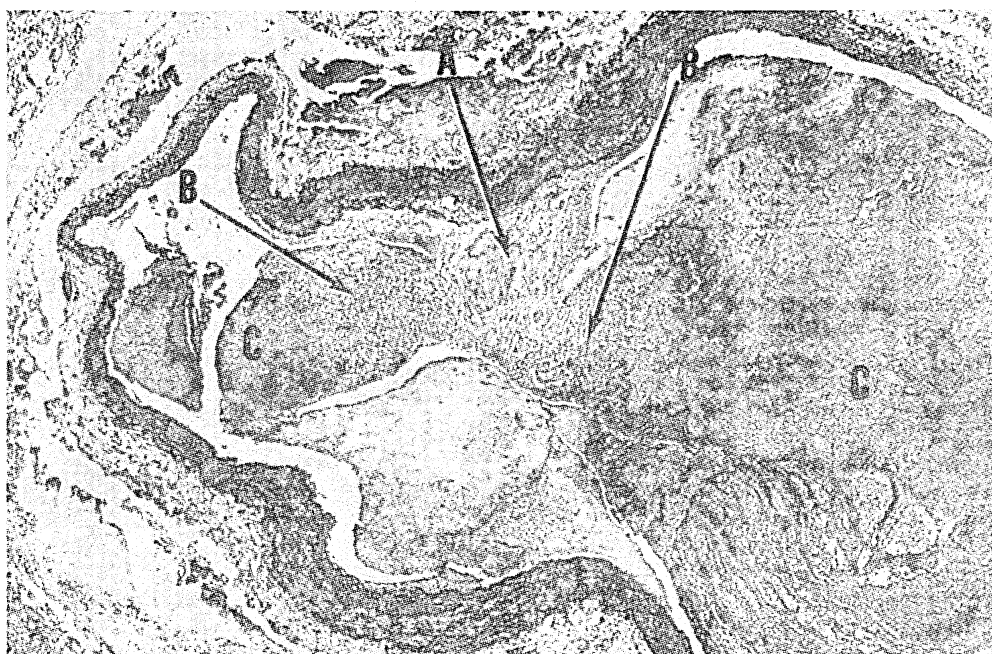


Fig 3.—Pulmonary artery. Base of thrombus (A), small and nodular, with organization and vascularization. Cellular extension (B) from base. Occlusive masses of fresh, laminated thrombus (C) (AFIP Neg 3708-1; Movat, reduced from $\times 17$).

Fig 4.—Higher magnification of portion of Fig 3. Note intimal thickening flanking fibrous base (A). Hemosiderin deposits in base. Cellular masses (B) extending from base to right and left. Fresh and unorganized laminated thrombus (C) (AFIP Neg 3714-1; Movat, reduced from $\times 56$).

